# 11.20.2023 CARS2

OF HEALTH SERVICES

0

ARIZONA BIOMEDICAL RESEARCH CENTRE



MEDICAL

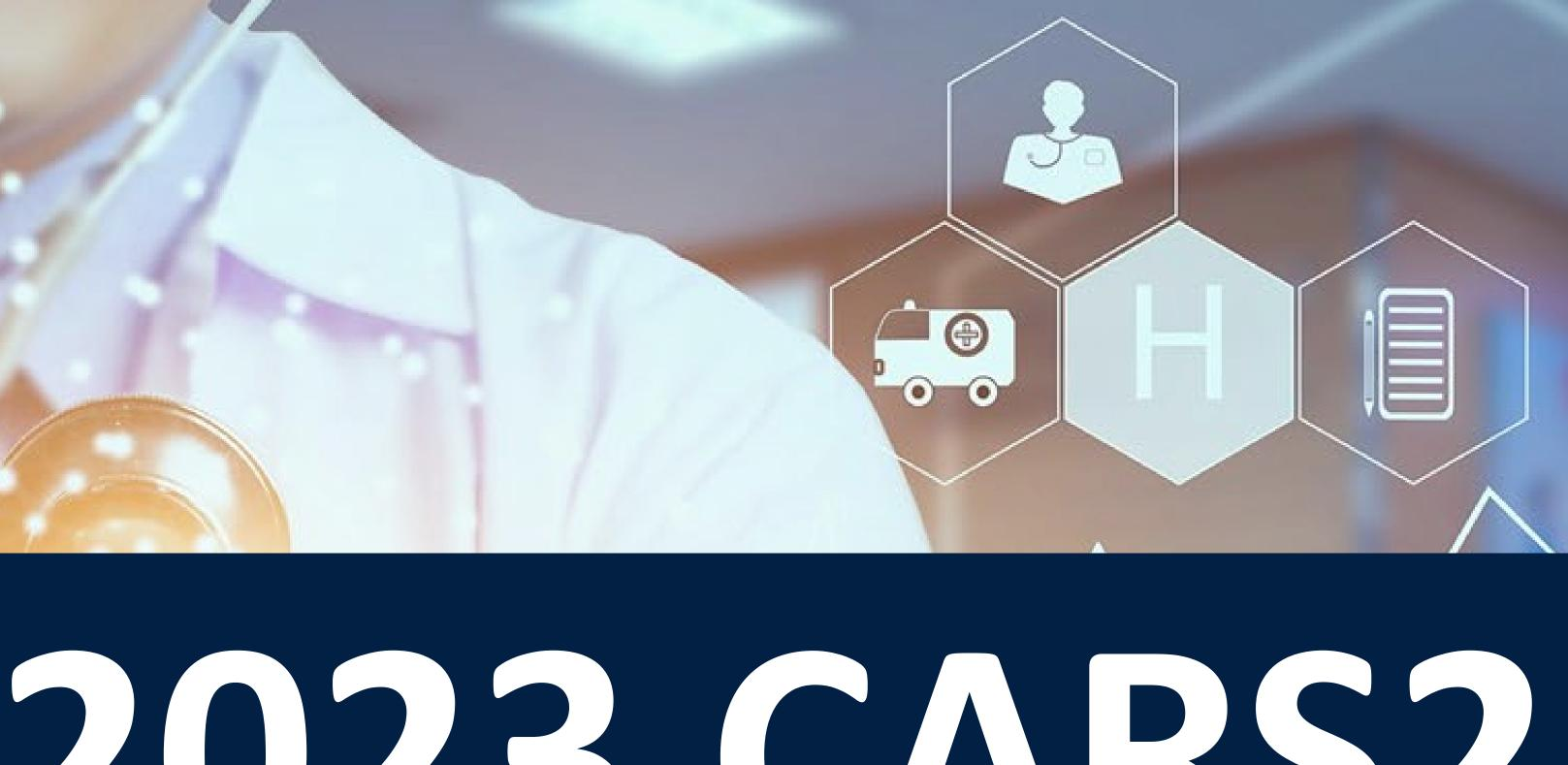

# REBUTTAL

## **FUTURE HEALTH**







## Rebuttal

# All Black Adults <u>SHOULD</u> Be Offered Genetic Screening for TTR Amyloidosis



## Rebuttal

# All Black Adults Should NOT Undergo Genetic Screening for TTR Variants



## Rebuttal....Well, maybe....

## **CardioNext®:** Analyses of 92 Genes Associated with Inherited Cardiomyopathies and Arrhythmias

RESULTS

TTR

SUMMARY

## **POSITIVE: Pathogenic Mutation Detected**

## INTERPRETATION

This individual is heterozygous for the p.V142I (c.424G>A) pathogenic mutation in the TTR gene.

Pathogenic Mutation: p.V1421

## Rebuttal....Well, maybe....

- Background: (pV142I)  $\bullet$

- $\bullet$
- ECGs show low voltage in all limb leads. lacksquare
- **Bilat carpal tunnel with repairs.**
- Echo thick walls with thickening of MV and AV leaflets. lacksquare
- **Recurrent Pleural effusions**
- **Family History**:  $\bullet$

• He had 6 siblings who all had carpal tunnel, and some were diagnosed with "fluid buildup". His youngest sister died last year from "fluid in her lungs".

- lacksquare
- He has 5 children
- 3 sons

- 2 daughters. Oldest daughter is 41 years old and already had carpal tunnel surgery. (After patients' diagnosis she had genetic testing and has the same genetic abnormality.)

A 76-year-old male (Black) with past medical history including systolic and diastolic HF-• The patient has had multiple emergency department visits with shortness of breath and thoracenteses. Orthopnea and sleeping in a chair since discharged from the hospital in April 2023.

Multiple older relatives with "dropsy" but they never knew what caused it. (several generations).

# Tab Blackshear

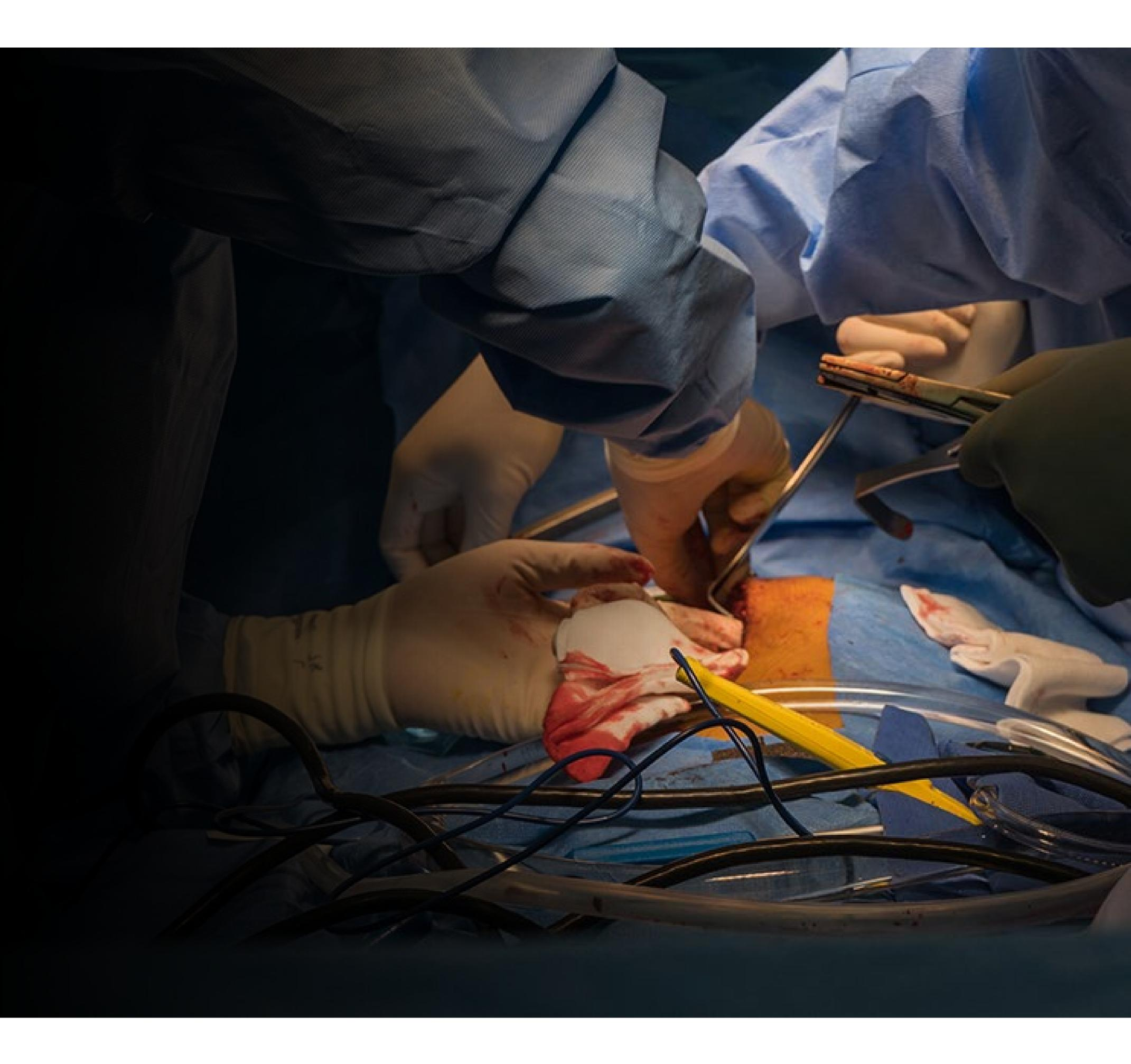

# Questions?

